Contents lists available at ScienceDirect

Journal of Equine Veterinary Science

journal homepage: www.j-evs.com

Equine Performance and Autonomic Nervous System Improvement After Joint Manipulation: A Case Study

Erin K. McQueen, Sarah E. Urban, Mike T. McQueen*

McQueen Animal Chiropractic and Research Institute, Washington, MO

ARTICLE INFO

Article history: Received 15 February 2017 Received in revised form 14 April 2017 Accepted 25 April 2017 Available online 11 May 2017

Keywords: Equine chiropractic Equine thermography Animal chiropractic

ABSTRACT

A nine-year-old gelding quarter horse, whose discipline is barrel racing, was experiencing difficulty performing tight turns around the barrels for 8 months prior to treatment. He demonstrated tail swishing as if aggravated when under the saddle, which would escalate to bucking for 3 weeks prior to treatment. This gelding had no previous history of bucking under the saddle. Static and motion palpation findings indicated multiple segmental joint fixations located throughout the spine and extremities. High-velocity low-amplitude adjustments were performed to address the joint fixations found during examination. A comparison of pre and post-treatment thermographic images showed a temperature change indicative of autonomic nervous system improvement caused by joint manipulation. A follow-up at two weeks revealed subjective long term improvements. Subjective, objective, and thermographic evidence indicated that segmental joint dysfunction was causing increased nociception and autonomic dysregulation, most notably over the sacroiliac joints, lateral front left cannon bone and right carpus. Previous research has indicated causative effects of joint manipulation on the autonomic nervous system and nociceptive processes. This case shows the positive thermographic effects post-adjustment on the nervous system, and a two week follow-up indicated that the gelding no longer showed signs or symptoms of pain. This case demonstrates how joint manipulation can affect the autonomic and nociceptive nervous systems in the equine patient.

© 2017 Elsevier Inc. All rights reserved.

* Corresponding author at: Mike T. McQueen, 1351 Jefferson Street, Washington, MO 63090.

E-mail address: drmikemcqueen@gmail.com (M.T. McQueen).

1. Introduction

According to the American Veterinary Chiropractic Association, "Over 1,100 animal chiropractic professionals have been certified since 1989" [1], yet the effects of equine joint manipulation on the autonomic nervous system, joint dysfunction, and performance are not well documented. Although there have been many articles and stories citing the benefit of animal chiropractic, there remains a lack of scientific research on the area [2]. Chiropractic in terms of treating people has a long established history and an ever improving research foundation supporting its use, but this foundation is lacking in equine chiropractic [3]. Equine chiropractic is a critical practice when attempting to identify the primary cause of lameness or poor performance caused by vertebral joint dysfunction and neuromusculoskeletal



Case Report





This information has not been presented outside the confines of McQueen Animal Chiropractic and Research Institute and the JEVS.

Animal care and welfare statement: All procedures were approved by the McQueen Animal Chiropractic and Research Institute (MACARI) Institutional Animal Care and Use Committee (IACUC).

Ethical approval statement: In regards to research on animals, this study was conducted and coordinated within the guidelines and policies of the Animal Welfare Act (AWA) enforced by the United States Department of Agriculture (USDA).

Conflict of interest statement: No third-party funding or support was received in connection with this study or the writing or publication of the manuscript. Funding sources did not have any involvement in the study design, data analysis, and interpretation, or writing and publication of the manuscript. Informed consent was obtained before treatment. The authors declare that there were no conflicts of interest.

^{0737-0806/\$ –} see front matter \odot 2017 Elsevier Inc. All rights reserved. http://dx.doi.org/10.1016/j.jevs.2017.04.012

disorders; the lack of research only hinders our ability to properly implement this practice [4].

Given the current advancement in thermographic technology, we are better able to document the effects of joint manipulation than ever before. To contribute scientific knowledge to the growing field of animal chiropractic, we formulated a hypothesis that segmental joint dysfunction identified by performance history, visual examination, static and motion palpation, spinal reflexes, and autonomic dysfunction present on thermography treated with joint manipulation will improve performance and autonomic dysfunction visible on posttreatment thermography.

The purpose of this case study is to show that equine pain and performance issues caused by segmental joint dysfunction can be resolved by joint manipulation. To objectively document this effect, we used thermography before and after treatment. Thermography is an ideal objective instrument because joint dysfunction affects the autonomic nervous system and the autonomic nervous system controls blood flow [2,5–12]. This case study is important because there is currently a lack of research that

 Table 1

 Location and restricted planes of motion of segmental dysfunctions.

LocationMotion Restricted in the Following PlanesC1 vertebraDorsal to ventral and cranial to caudal on leftC3 vertebraRotation from right to left and dorsal to ventralC4 vertebraRotation from left to rightC5 vertebraRotation from left to rightC6 vertebraRotation from left to rightT4 vertebraRotation from right to leftT5 vertebraRotation from right to leftT6 vertebraRotation from right to leftT14 vertebraRotation from right to leftT15 vertebraRotation from right to left and dorsal to ventralT15 vertebraRotation from right to left and dorsal to ventralT16 vertebraRotation from right to left and dorsal to ventralT17 vertebraRotation from left to right and dorsal to ventralT18 vertebraRotation from left to right and dorsal to ventralL1 vertebraRotation from right to left and dorsal to ventralL3 vertebraRotation from right to left and dorsal to ventralL4 vertebraRotation from right to left and dorsal to ventralL5 vertebraRotation from right to left and dorsal to ventralLeft sacroiliac jointDorsal to ventralRight sacroiliac jointDorsal to ventralRight T13 ribDorsal to ventralLeft to rightRotation from internal to caudalLeft glenohumeralRotation from internal to externalRight distal femurRotation from internal to medialLeft distal femurRotation from internal to medialLef		
caudal on leftC3 vertebraRotation from right to left and dorsal to ventralC4 vertebraRotation from right to leftC5 vertebraRotation from left to rightC6 vertebraRotation from left to rightT4 vertebraRotation from left to rightT5 vertebraRotation from right to leftT6 vertebraRotation from right to leftT6 vertebraRotation from right to leftT14 vertebraRotation from right to leftT15 vertebraRotation from right to left and dorsal to ventralT15 vertebraRotation from right to left and dorsal to ventralT16 vertebraRotation from right to left and dorsal to ventralT17 vertebraRotation from left to right and dorsal to ventralT18 vertebraRotation from left to right and dorsal to ventralL1 vertebraRotation from left to right and dorsal to ventralL2 vertebraRotation from right to left and dorsal to ventralL3 vertebraRotation from right to left and dorsal to ventralL4 vertebraRotation from right to left and dorsal to ventralL5 vertebraRotation from right to left and dorsal to ventralLeft sacroiliac jointDorsal to ventralSternumLeft to rightRight T13 ribDorsal to ventralLeft T14 ribDorsal to ventral and caudal to cranialLeft T14 ribDorsal to ventral and cranial to caudalLeft glenohumeralRotation from internal to externalRight distal femurRotation from interal to medial	Location	Motion Restricted in the Following Planes
C3 vertebra Rotation from right to left and dorsal to ventral C4 vertebra Rotation from left to right C5 vertebra Rotation from left to right T4 vertebra Rotation from left to right T5 vertebra Rotation from right to left T6 vertebra Rotation from right to left T14 vertebra Rotation from right to left T14 vertebra Rotation from right to left T15 vertebra Rotation from right to left and dorsal to ventral T15 vertebra Rotation from right to left and dorsal to ventral T15 vertebra Rotation from right to left and dorsal to ventral T16 vertebra Rotation from right to left and dorsal to ventral T17 vertebra Rotation from left to right and dorsal to ventral T18 vertebra Rotation from left to right and dorsal to ventral T18 vertebra Rotation from left to right and dorsal to ventral L1 vertebra Rotation from left to right and dorsal to ventral L3 vertebra Rotation from right to left and dorsal to ventral L5 vertebra Rotation from right to left and dorsal to ventral L5 vertebra Rotation from right to left and dorsal to ventral L5 vertebra Rotation from right to left and dorsal to ventral L5 vertebra Rotation from right to left and dorsal to ventral L4 the sacroiliac joint Dorsal to ventral Left sacroiliac joint Dorsal to ventral Left sacroiliac joint Dorsal to ventral Left to right Right T13 rib Dorsal to ventral Left T13 rib Dorsal to ventral Left T14 rib Dorsal to ventral and caudal to cranial Left T14 rib Dorsal to ventral and caudal to cranial Left glenohumeral Rotation from internal to external Right distal femur Rotation from internal to medial Left glenohumeral Rotation from internal to medial Left distal femur Rotation from internal to medial Left distal femur Rotation from internal to medial Left proximal tibia Rotation from internal to medial Left pontal to lateral Rotation from internal to medial Left pontal to lateral to medial to lateral Right calcaneus Rotation from internal to medial	C1 vertebra	Dorsal to ventral and cranial to
dorsal to ventralC4 vertebraRotation from right to leftC5 vertebraRotation from left to rightC6 vertebraRotation from left to rightT4 vertebraRotation from left to rightT5 vertebraRotation from right to leftT6 vertebraRotation from right to leftT14 vertebraRotation from right to leftT15 vertebraRotation from right to leftT17 vertebraRotation from right to left and dorsal to ventralT15 vertebraRotation from right to left and dorsal to ventralT16 vertebraRotation from right to left and dorsal to ventralT17 vertebraRotation from left to right and dorsal to ventralT18 vertebraRotation from left to right and dorsal to ventralL1 vertebraRotation from left to right and dorsal to ventralL2 vertebraRotation from right to left and dorsal to ventralL3 vertebraRotation from right to left and dorsal to ventralL5 vertebraRotation from right to left and dorsal to ventralLeft sacroiliac jointDorsal to ventralRight sacroiliac jointDorsal to ventralRight T13 ribDorsal to ventralLeft T14 ribDorsal to ventralLeft to rightRotation from internal on caudal to cranialLeft tighendumeralRotation from internal to externalRight distal femurRotation from internal to externalRight distal femurRotation from interal to medialLeft distal femurRotation from interal to medialLeft oright f		caudal on left
C4 vertebraRotation from right to leftC5 vertebraRotation from left to rightC6 vertebraRotation from left to rightT4 vertebraRotation from left to rightT5 vertebraRotation from right to leftT6 vertebraRotation from right to leftT14 vertebraRotation from right to leftT15 vertebraRotation from right to leftT14 vertebraRotation from right to left and dorsal to ventralT15 vertebraRotation from right to left and dorsal to ventralT16 vertebraRotation from right to left and dorsal to ventralT17 vertebraRotation from left to right and dorsal to ventralT18 vertebraRotation from left to right and dorsal to ventralT18 vertebraRotation from left to right and dorsal to ventralL1 vertebraRotation from right to left and dorsal to ventralL2 vertebraRotation from right to left and dorsal to ventralL3 vertebraRotation from right to left and dorsal to ventralL5 vertebraDorsal to ventralLeft sacroiliac jointVentral to dorsal ventral to dorsal sacral baseSternumLeft to right Right T13 ribDorsal to ventral left T14 ribDorsal to ventral and caudal to cranial left to right Right distal femur Rotation from internal to medial left distal femurRotation from internal to medial left distal femurRotation from internal to medial left and caudal tibiaRotation from internal to medial left distal femurRotation from internal to medial left oright </td <td>C3 vertebra</td> <td>Rotation from right to left and</td>	C3 vertebra	Rotation from right to left and
C5 vertebraRotation from left to rightC6 vertebraRotation from left to rightT4 vertebraRotation from left to rightT5 vertebraRotation from right to leftT6 vertebraRotation from right to leftT14 vertebraRotation from right to leftT14 vertebraRotation from right to left and dorsal to ventralT15 vertebraRotation from right to left and dorsal to ventralT15 vertebraRotation from right to left and dorsal to ventralT17 vertebraRotation from right to left and dorsal to ventralT17 vertebraRotation from left to right and dorsal to ventralT18 vertebraRotation from left to right and dorsal to ventralL1 vertebraRotation from left to right and dorsal to ventralL2 vertebraRotation from right to left and dorsal to ventralL3 vertebraRotation from right to left and dorsal to ventralL5 vertebraRotation from right to left and dorsal to ventralLeft sacroiliac jointDorsal to ventralSacral baseDorsal to ventralSternumLeft to rightRight T13 ribDorsal to ventralLeft glenohumeralRotation from internal to caudalLeft glenohumeralRotation from internal to medialLeft distal femurRotation from int		dorsal to ventral
C6 vertebraRotation from left to rightT4 vertebraRotation from left to rightT5 vertebraRotation from right to leftT6 vertebraRotation from right to leftT14 vertebraRotation from right to leftT14 vertebraRotation from right to left and dorsal to ventralT15 vertebraRotation from right to left and dorsal to ventralT16 vertebraRotation from right to left and dorsal to ventralT17 vertebraRotation from right to left and dorsal to ventralT17 vertebraRotation from left to right and dorsal to ventralT18 vertebraRotation from left to right and dorsal to ventralT18 vertebraRotation from left to right and dorsal to ventralL1 vertebraRotation from left to right and dorsal to ventralL3 vertebraRotation from right to left and dorsal to ventralL4 vertebraRotation from right to left and dorsal to ventralL5 vertebraRotation from right to left and dorsal to ventralLeft sacroiliac jointDorsal to ventralSacral baseDorsal to ventralLeft T13 ribDorsal to ventralLeft T14 ribDorsal to ventral and caudal to cranial Left T14 ribLeft glenohumeralRotation from internal to ecaudal Left glenohumeralRight distal femurRotation from internal to medial Left distal femurRight distal femurRotation from interal to medial Left proximal tibiaRotation from interal to medial Left distal femurRotation from interal to medial	C4 vertebra	Rotation from right to left
T4 vertebraRotation from left to rightT5 vertebraRotation from right to leftT6 vertebraRotation from right to leftT14 vertebraRotation from right to leftT14 vertebraRotation from right to left and dorsal to ventralT15 vertebraRotation from right to left and dorsal to ventralT16 vertebraRotation from right to left and dorsal to ventralT17 vertebraRotation from right to left and dorsal to ventralT18 vertebraRotation from left to right and dorsal to ventralT18 vertebraRotation from left to right and dorsal to ventralL1 vertebraRotation from left to right and dorsal to ventralL2 vertebraRotation from left to right and dorsal to ventralL3 vertebraRotation from right to left and dorsal to ventralL5 vertebraRotation from right to left and dorsal to ventralLeft sacroiliac jointDorsal to ventralSternumLeft to rightRight T13 ribDorsal to ventralLeft T13 ribDorsal to ventralLeft T14 ribDorsal to ventralLeft glenohumeralRotation from internal to caudalLeft glenohumeralRotation from internal to externalRight distal femurRotation from internal to medialLeft distal femurRotation fr	C5 vertebra	Rotation from left to right
T5 vertebraRotation from right to leftT6 vertebraRotation from right to leftT14 vertebraRotation from right to left and dorsal to ventralT15 vertebraRotation from right to left and dorsal to ventralT16 vertebraRotation from right to left and dorsal to ventralT17 vertebraRotation from right to left and dorsal to ventralT18 vertebraRotation from left to right and dorsal to ventralT17 vertebraRotation from left to right and dorsal to ventralT18 vertebraRotation from left to right and dorsal to ventralL1 vertebraRotation from right to left and dorsal to ventralL2 vertebraRotation from right to left and dorsal to ventralL3 vertebraRotation from right to left and dorsal to ventralL5 vertebraRotation from right to left and dorsal to ventralLeft sacroiliac jointDorsal to ventralRight sacroiliac jointDorsal to ventralSternumLeft to rightRight T13 ribDorsal to ventralLeft T14 ribDorsal to ventral and caudal to cranialLeft trightRotation from internal no caudalLeft glenohumeralRotation from internal to caudalLeft glenohumeralRotation from internal to externalRight distal femurRotation from internal to medialLeft distal femurRotation from internal t	C6 vertebra	Rotation from left to right
T6 vertebraRotation from right to leftT14 vertebraRotation from right to left and dorsal to ventralT15 vertebraRotation from right to left and dorsal to ventralT16 vertebraRotation from right to left and dorsal to ventralT17 vertebraRotation from right to left and dorsal to ventralT18 vertebraRotation from left to right and dorsal to ventralT18 vertebraRotation from left to right and dorsal to ventralT18 vertebraRotation from left to right and dorsal to ventralL1 vertebraRotation from left to right and dorsal to ventralL3 vertebraRotation from right to left and dorsal to ventralL5 vertebraRotation from right to left and dorsal to ventralLeft sacroiliac jointDorsal to ventralRight sacroiliac jointDorsal to ventralSternumLeft to rightRight T13 ribDorsal to ventralLeft T14 ribDorsal to ventralLeft glenohumeralRotation from internal no caudalLeft glenohumeralRotation from internal to externalRight distal femurRotation from internal to medialLeft glenohumeralRotation from internal to medialLeft distal femurRotation from internal to medialLeft orightRotation from internal to medialLeft glenohumeralRotation from internal to medialLeft distal femurRotation from internal to medialLeft distal femurRotation from medial to lateralRight calcaneusRotation from medial to lateral <td>T4 vertebra</td> <td>Rotation from left to right</td>	T4 vertebra	Rotation from left to right
T14 vertebraRotation from right to left and dorsal to ventralT15 vertebraRotation from right to left and dorsal to ventralT16 vertebraRotation from right to left and dorsal to ventralT17 vertebraRotation from left to right and dorsal to ventralT18 vertebraRotation from left to right and dorsal to ventralT18 vertebraRotation from left to right and dorsal to ventralT18 vertebraRotation from left to right and dorsal to ventralL1 vertebraRotation from left to right and dorsal to ventralL3 vertebraRotation from right to left and dorsal to ventralL5 vertebraRotation from right to left and dorsal to ventralLeft sacroiliac jointDorsal to ventralRight sacroiliac jointDorsal to ventralSternumLeft to rightRight T13 ribDorsal to ventralLeft T14 ribDorsal to ventralLeft glenohumeralRotation from internal to caudalLeft glenohumeralRotation from internal to medialLeft distal femurRotation from internal to medialLeft distal femurRotation from internal to medialLeft to rightRotation from internal to medialLeft to rightRotation from internal to medialLeft to rightRotation from internal to externalRight distal femurRotation from internal to medialLeft distal femurRotation from internal to medialLeft distal femurRotation from medial to lateralRight calcaneusRotation from medial to medial	T5 vertebra	Rotation from right to left
dorsal to ventralT15 vertebraRotation from right to left and dorsal to ventralT16 vertebraRotation from right to left and dorsal to ventralT17 vertebraRotation from left to right and dorsal to ventralT17 vertebraRotation from left to right and dorsal to ventralT18 vertebraRotation from left to right and dorsal to ventralT18 vertebraRotation from left to right and dorsal to ventralL1 vertebraRotation from left to right and dorsal to ventralL3 vertebraRotation from right to left and dorsal to ventralL5 vertebraRotation from right to left and dorsal to ventralLeft sacroiliac jointDorsal to ventralSacral baseDorsal to ventralSternumLeft to rightRight T13 ribDorsal to ventralLeft T14 ribDorsal to ventralLeft glenohumeralRotation from internal to caudalLeft glenohumeralRotation from internal to medialLeft distal femurRotation from medial to lateralRight calcaneusRotation from medial to medial	T6 vertebra	Rotation from right to left
T15 vertebraRotation from right to left and dorsal to ventralT16 vertebraRotation from right to left and dorsal to ventralT17 vertebraRotation from left to right and dorsal to ventralT18 vertebraRotation from left to right and dorsal to ventralT18 vertebraRotation from left to right and dorsal to ventralL1 vertebraRotation from left to right and dorsal to ventralL3 vertebraRotation from right to left and dorsal to ventralL5 vertebraRotation from right to left and dorsal to ventralLeft sacroiliac jointDorsal to ventralSternumLeft to rightRight f13 ribDorsal to ventralLeft T14 ribDorsal to ventralLeft timeRotation from rightLeft timeRotation from rightRight f13 ribDorsal to ventralLeft f14 ribDorsal to ventralLeft f14 ribDorsal to ventral and caudal to cranial Left f14 ribLeft glenohumeralRotation from internal to externalRight distal femurRotation from lateral to medial Left fistal femurRotation from nedial to from right ibiaRotation from nedial to lateral Right calcaneus	T14 vertebra	Rotation from right to left and
dorsal to ventralT16 vertebraRotation from right to left and dorsal to ventralT17 vertebraRotation from left to right and dorsal to ventralT18 vertebraRotation from left to right and dorsal to ventralT18 vertebraRotation from left to right and dorsal to ventralL1 vertebraRotation from left to right and dorsal to ventralL2 vertebraRotation from right to left and dorsal to ventralL3 vertebraRotation from right to left and dorsal to ventralL5 vertebraRotation from right to left and dorsal to ventralLeft sacroiliac jointDorsal to ventralKight sacroiliac jointVentral to dorsal SternumSternumLeft to rightRight T13 ribDorsal to ventralLeft T14 ribDorsal to ventral and caudal to cranial Left to rightRight distal femurRotation from internal to external Right distal femurRotation from internal to medial Left distal femurRotation from internal to medial Left affer to rightRight distal femurRotation from lateral to medial Left proximal tibiaRotation from netral to medial Left distal femurRotation from medial to lateral Right calcaneus		dorsal to ventral
T16 vertebraRotation from right to left and dorsal to ventralT17 vertebraRotation from left to right and dorsal to ventralT18 vertebraRotation from left to right and dorsal to ventralT18 vertebraRotation from left to right and dorsal to ventralL1 vertebraRotation from left to right and dorsal to ventralL3 vertebraRotation from right to left and dorsal to ventralL5 vertebraRotation from right to left and dorsal to ventralL5 vertebraDorsal to ventralLeft sacroiliac jointDorsal to ventralSternumLeft to rightRight sacroiliac jointVentral to dorsalSternumLeft to rightRight T13 ribDorsal to ventralLeft T14 ribDorsal to ventralLeft glenohumeralRotation from internal no caudalLeft glenohumeralRotation from internal to externalRight distal femurRotation from lateral to medialLeft distal femurRotation from lateral to medialLeft distal femurRotation from medial to lateralRight calcaneusRotation from lateral to medial	T15 vertebra	Rotation from right to left and
dorsal to ventral T17 vertebra Rotation from left to right and dorsal to ventral T18 vertebra Rotation from left to right and dorsal to ventral L1 vertebra Rotation from left to right and dorsal to ventral L3 vertebra Rotation from right to left and dorsal to ventral L5 vertebra Rotation from right to left and dorsal to ventral L5 vertebra Rotation from right to left and dorsal to ventral L6ft sacroiliac joint Dorsal to ventral Right sacroiliac joint Ventral to dorsal Sacral base Dorsal to ventral Left to right Right T13 rib Dorsal to ventral Left T14 rib Dorsal to ventral and caudal to cranial Left T14 rib Dorsal to ventral and caudal to cranial Left glenohumeral Rotation from internal to external Right distal femur Rotation from lateral to medial Left distal femur Rotation from lateral to medial Left prisel to right Rotation from lateral to medial Left glenohumeral Rotation from lateral to medial Left glenohumeral Kotation from medial to lateral Right calcaneus Rotation from lateral to medial		dorsal to ventral
T17 vertebraRotation from left to right and dorsal to ventralT18 vertebraRotation from left to right and dorsal to ventralL1 vertebraRotation from left to right and dorsal to ventralL3 vertebraRotation from right to left and dorsal to ventralL5 vertebraRotation from right to left and dorsal to ventralL5 vertebraRotation from right to left and dorsal to ventralL6 sacroiliac jointDorsal to ventralLeft sacroiliac jointDorsal to ventralSacral baseDorsal to ventralSternumLeft to rightRight T13 ribDorsal to ventralLeft T14 ribDorsal to ventral and caudal to cranialLeft glenohumeralRotation from internal to externalRight distal femurRotation from internal to medialLeft glenohumeralRotation from internal to medialLeft distal femurRotation from internal to medialLeft glenohumeralRotation from internal to medialLeft distal femurRotation from internal to medialLeft distal femurRotation from internal to medialLeft glenohumeralRotation from internal to medialLeft distal femurRotation from internal to medialLeft glenohumeralRotation from internal to medialLeft distal femurRotation from internal to medialLeft distal femurRotation from medial to internalRight calcaneusRotation from internal to medial	T16 vertebra	Rotation from right to left and
dorsal to ventralT18 vertebraRotation from left to right and dorsal to ventralL1 vertebraRotation from left to right and dorsal to ventralL3 vertebraRotation from right to left and dorsal to ventralL5 vertebraRotation from right to left and dorsal to ventralL6 vertebraRotation from right to left and dorsal to ventralL5 vertebraRotation from right to left and dorsal to ventralL6 sacroiliac jointDorsal to ventralSacral baseDorsal to ventralSternumLeft to rightRight T13 ribDorsal to ventral and caudal to cranialLeft T14 ribDorsal to ventralLeft glenohumeralRotation from internal to externalRight distal femurRotation from lateral to medialLeft distal femurRotation from nedial to lateralRight calcaneusRotation from lateral to medial		dorsal to ventral
T18 vertebraRotation from left to right and dorsal to ventralL1 vertebraRotation from left to right and dorsal to ventralL3 vertebraRotation from right to left and dorsal to ventralL5 vertebraRotation from right to left and dorsal to ventralL6 sacroiliac jointDorsal to ventralL6 sacroiliac jointVentral to dorsalSacral baseDorsal to ventralSternumLeft to rightRight T13 ribDorsal to ventralLeft T14 ribDorsal to ventralLeft glenohumeralRotation from internal to caudalLeft jenohumeralRotation from internal to medialLeft distal femurRotation from lateral to medialLeft distal femurRotation from nedial to lateralRight calcaneusRotation from lateral to medial	T17 vertebra	Rotation from left to right and
dorsal to ventralL1 vertebraRotation from left to right and dorsal to ventralL3 vertebraRotation from right to left and dorsal to ventralL5 vertebraRotation from right to left and dorsal to ventralL5 vertebraRotation from right to left and dorsal to ventralLeft sacroiliac jointDorsal to ventralRight sacroiliac jointVentral to dorsal SternumSternumLeft to rightRight T13 ribDorsal to ventralLeft T13 ribDorsal to ventral norsal to ventralLeft timeRotation from internal to caudal to ventralLeft timeRotation from internal to externalRight distal femurRotation from lateral to medial teft distal femurRotation from nedial to lateral Right calcaneusRotation from lateral to medial		dorsal to ventral
L1 vertebraRotation from left to right and dorsal to ventralL3 vertebraRotation from right to left and dorsal to ventralL5 vertebraRotation from right to left and dorsal to ventralL5 vertebraRotation from right to left and dorsal to ventralLeft sacroiliac jointDorsal to ventralRight sacroiliac jointVentral to dorsalSacral baseDorsal to ventralSternumLeft to rightRight T13 ribDorsal to ventralLeft T14 ribDorsal to ventral and caudal to cranialLeft tiglenohumeralRotation from internal to externalRight distal femurRotation from lateral to medialLeft distal femurRotation from medial to lateralRight calcaneusRotation from lateral to medial	T18 vertebra	Rotation from left to right and
dorsal to ventralL3 vertebraRotation from right to left and dorsal to ventralL5 vertebraRotation from right to left and dorsal to ventralL5 vertebraRotation from right to left and dorsal to ventralLeft sacroiliac jointDorsal to ventralRight sacroiliac jointVentral to dorsalSacral baseDorsal to ventral on rightSternumLeft to rightRight T13 ribDorsal to ventralLeft T14 ribDorsal to ventral and caudal to cranialLeft glenohumeralRotation from internal to externalRight distal femurRotation from lateral to medialLeft torightRotation from medial to lateralRight calcaneusRotation from lateral to medial		dorsal to ventral
L3 vertebraRotation from right to left and dorsal to ventralL5 vertebraRotation from right to left and dorsal to ventralL5 vertebraRotation from right to left and dorsal to ventralLeft sacroiliac jointDorsal to ventralRight sacroiliac jointVentral to dorsalSacral baseDorsal to ventralSternumLeft to rightRight T13 ribDorsal to ventralLeft T14 ribDorsal to ventral and caudal to cranialLeft glenohumeralRotation from internal to externalRight distal femurRotation from lateral to medialLeft torsimal tibiaRotation from medial to lateralRight calcaneusRotation from lateral to medial	L1 vertebra	Rotation from left to right and
dorsal to ventralL5 vertebraRotation from right to left and dorsal to ventralLeft sacroiliac jointDorsal to ventralRight sacroiliac jointVentral to dorsalSacral baseDorsal to ventral on rightSternumLeft to rightRight T13 ribDorsal to ventral and caudal to cranialLeft T14 ribDorsal to ventral and caudal to cranialLeft glenohumeralRotation from internal to externalRight distal femurRotation from lateral to medialLeft orightRotation from nedial to lateralRight clacaneusRotation from lateral to medial		dorsal to ventral
L5 vertebraRotation from right to left and dorsal to ventralLeft sacroiliac jointDorsal to ventralRight sacroiliac jointVentral to dorsalSacral baseDorsal to ventralSternumLeft to rightRight T13 ribDorsal to ventralLeft T14 ribDorsal to ventral and caudal to cranialLeft T14 ribDorsal to ventral and cranial to caudalLeft tiglenohumeralRotation from internal to externalRight distal femurRotation from lateral to medialLeft of stal femurRotation from medial to lateralRight calcaneusRotation from lateral to medial	L3 vertebra	Rotation from right to left and
dorsal to ventralLeft sacroiliac jointDorsal to ventralRight sacroiliac jointVentral to dorsalSacral baseDorsal to ventral on rightSternumLeft to rightRight T13 ribDorsal to ventralLeft T13 ribDorsal to ventralLeft T14 ribDorsal to ventral and caudal to cranialLeft tiglenohumeralRotation from internal to externalRight distal femurRotation from lateral to medialLeft of stal femurRotation from medial to lateralRight calcaneusRotation from lateral to medial		dorsal to ventral
Left sacroiliac jointDorsal to ventralRight sacroiliac jointVentral to dorsalSacral baseDorsal to ventral on rightSternumLeft to rightRight T13 ribDorsal to ventralLeft T14 ribDorsal to ventral and caudal to cranialLeft T14 ribDorsal to ventral and cranial to caudalLeft glenohumeralRotation from internal to externalRight distal femurRotation from lateral to medialLeft proximal tibiaRotation from medial to lateralRight calcaneusRotation from lateral to medial	L5 vertebra	Rotation from right to left and
Right sacroiliac jointVentral to dorsalSacral baseDorsal to ventral on rightSternumLeft to rightRight T13 ribDorsal to ventralLeft T13 ribDorsal to ventralLeft T14 ribDorsal to ventral and caudal to cranialLeft T14 ribDorsal to ventral and cranial to caudalLeft glenohumeralRotation from internal to externalRight distal femurRotation from lateral to medialLeft total femurRotation from medial to lateralRight calcaneusRotation from lateral to medial		dorsal to ventral
Sacral baseDorsal to ventral on rightSternumLeft to rightRight T13 ribDorsal to ventralLeft T13 ribDorsal to ventral and caudal to cranialLeft T14 ribDorsal to ventral and caudal to cranialLeft glenohumeralRotation from internal to externalRight distal femurRotation from lateral to medialLeft total femurRotation from medial to lateralRight calcaneusRotation from lateral to medial	Left sacroiliac joint	Dorsal to ventral
SternumLeft to rightRight T13 ribDorsal to ventralLeft T13 ribDorsal to ventral and caudal to cranialLeft T14 ribDorsal to ventral and cranial to caudalLeft T14 ribDorsal to ventral and cranial to caudalLeft glenohumeralRotation from internal to externalRight distal femurRotation from lateral to medialLeft proximal tibiaRotation from medial to lateralRight calcaneusRotation from lateral to medial	Right sacroiliac joint	Ventral to dorsal
Right T13 ribDorsal to ventralLeft T13 ribDorsal to ventral and caudal to cranialLeft T14 ribDorsal to ventral and cranial to caudalLeft T14 ribDorsal to ventral and cranial to caudalLeft glenohumeralRotation from internal to externalRight distal femurRotation from lateral to medialLeft distal femurRotation from medial to lateralLeft proximal tibiaRotation from nedial to lateralRight calcaneusRotation from lateral to medial	Sacral base	Dorsal to ventral on right
Left T13 ribDorsal to ventral and caudal to cranialLeft T14 ribDorsal to ventral and cranial to caudalLeft glenohumeralRotation from internal to externalRight distal femurRotation from lateral to medialLeft distal femurRotation from nedial to lateralLeft proximal tibiaRotation from nedial to lateralRight calcaneusRotation from lateral to medial	Sternum	Left to right
Left T14 ribDorsal to ventral and cranial to caudalLeft glenohumeralRotation from internal to externalRight distal femurRotation from lateral to medialLeft distal femurRotation from lateral to medialLeft proximal tibiaRotation from medial to lateralRight calcaneusRotation from lateral to medial	0	Dorsal to ventral
Left glenohumeralRotation from internal to externalRight distal femurRotation from lateral to medialLeft distal femurRotation from lateral to medialLeft proximal tibiaRotation from medial to lateralRight calcaneusRotation from lateral to medial	Left T13 rib	Dorsal to ventral and caudal to cranial
Rightdistal femurRotation from lateral to medialLeftdistal femurRotation from lateral to medialLeftproximal tibiaRotation from medial to lateralRightcalcaneusRotation from lateral to medial		Dorsal to ventral and cranial to caudal
Left distal femur Rotation from lateral to medial Left proximal tibia Rotation from medial to lateral Right calcaneus Rotation from lateral to medial		
Left proximal tibia Rotation from medial to lateral Right calcaneus Rotation from lateral to medial	0	
Right calcaneus Rotation from lateral to medial		
Left calcaneus Rotation from lateral to medial		
	Left calcaneus	Rotation from lateral to medial

provides objective quantitative and qualitative data that support joint manipulation effects on the equine patient.

2. Clinical Findings

The patient was a 9-year-old gelding Quarter Horse, with a weight around 1,300 lbs, whose discipline was barrel racing. Eight months before treatment, he experienced difficultly when attempting to make tight turns around the barrels. Three weeks before treatment, he demonstrated tail swishing as if aggravated when under the saddle, which escalated to bucking. This gelding had no previous history of bucking under the saddle. Visual inspection was normal. Pretreatment thermographic images were taken using the Veterinarian Guidelines for Infrared Thermography set by the American Academy of Thermography [5]. The principle investigator used a FLIR 420bx (infrared camera, Wilsonville, OR) thermographic camera which is capable of a resolution of 640×480 pixels with software enhancement. Camera distance from the gelding when taking photographs were taken was 8 feet, and the gelding was located in a barn with no moving air present for greater than 2 hours before treatment; the environment was otherwise controlled. Previous research on static palpation has indicated that the palpation of painful areas has a higher degree of interexaminer and intraexaminer reliability than the palpation for landmarks [6]. Here, static palpation produced palpatory tenderness over the left sacroiliac (SI) joint and over the thoracolumbar junction bilaterally with mild severity. On testing the paraspinal reflexes, it was noted that they were absent bilaterally. Upon motion palpation of the gelding's joints, the following fixations and corresponding restricted plane of motion were noted in Table 1.

3. Treatment and Outcome

The gelding received treatment in the form of spinal and extra-spinal manual high-velocity low-amplitude adjustments to correct the joint fixations noted on examination. High-velocity low-amplitude adjustments or manipulations have been previous defined as a highspeed low-force thrust in the plane of a joint when that joint is at its physiological end range [7]. Posttreatment thermographic images were taken 20 minutes after treatment, and the gelding remained calm and in the temperature controlled environment per the Veterinarian Guidelines for Infrared Thermography set by the American Academy of Thermography [5]. After 2 weeks, a follow-up on the geldings previous subjective issues revealed that he was no longer bucking or swishing his tail in aggravation while under the saddle. His barrel turns were normal, and the owner stated that his lead changes became quicker and his trot and lope were smoother then before he was symptomatic.

4. Clinical Relevance

The connection between subjective and objective improvement after joint manipulation in the equine model is difficult to document. However, thermography is a

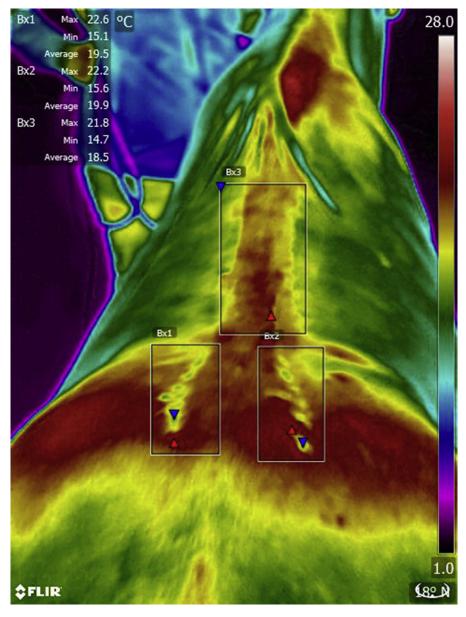

Fig. 1. Pre-treatment dorsal thermographic image.

quantitative and qualitative noninvasive objective measure that has been shown to be repeatable and reliable [8]. In this case, thermography helps to demonstrate a causative relationship among joint manipulation, performance, and the autonomic nervous system. It has been well documented that joint manipulation can affect the autonomic nervous system [5,8]. Previous research has indicated that an autonomic nervous system dysfunction can be objectively observed using thermography [2,9–11,13]. This nerve dysfunction can be seen on thermographic images by locating hypothermic areas though the assessment of asymmetrical temperature distributions, well-defined borders of temperature difference, and a temperature difference from the surrounding area by at least 1°C [5]. Interesting to this case is that Von Schweinitz [14] stated that "Chronic pain syndromes often involve persistent increased sympathetic nervous tone causing regionalized hypothermia from vasoconstriction." This case reveals a unique thermographic presentation consisting of bilateral SI joints, lateral front left cannon bone, and lateral and medial right carpus joint hypothermic vasogenic changes caused by their associated joint dysfunction; this is best seen in Figs. 1–3, respectively. Due to the highly specific temperature differences in very short distances over the SI joints (Fig. 1), comparing minimum pretreatment and posttreatment temperatures gives a better representation of the effects the treatment had rather than observing average or maximum temperature changes pretreatment

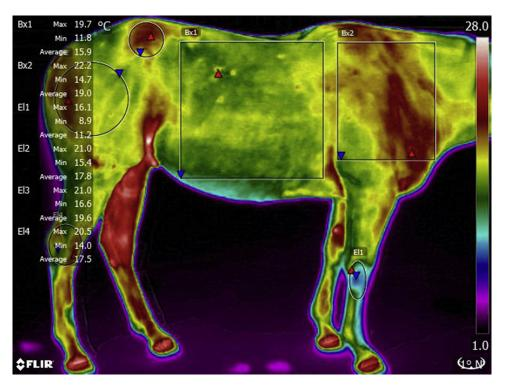

Fig. 2. Pre-treatment right lateral thermographic image.

and posttreatment. As Fig. 4 depicts, minimum temperature changes pretreatment and posttreatment over the right and left SI joints were 2.6°C and 1.9°C, respectively. Here, we see greater than the required minimum of 1° C change necessary to indicate a vasogenic change. Assessment of the lateral right carpus can be best analyzed by the

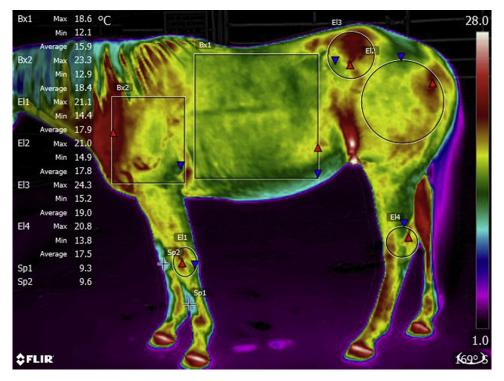

Fig. 3. Pre-treatment left lateral thermographic image.

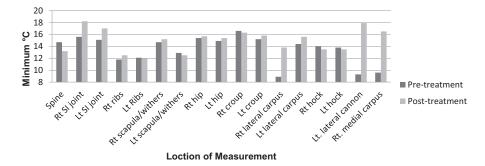

Fig. 4. Minimum measured temperatures within the areas of interest.

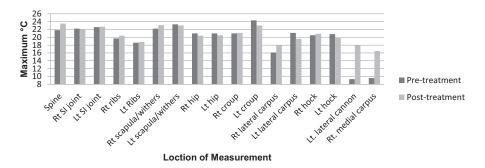

Fig. 5. Maximum measured temperatures within the areas of interest.

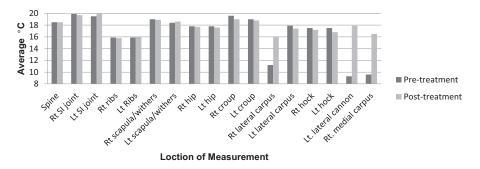

Fig. 6. Average measured temperatures within the areas of interest.

difference in minimum, maximum, and average temperatures pretreatment and posttreatment (Figs. 4–6). Average temperature readings indicate that the lateral right and left carpus increased 3.8°C and decreased 0.5°C, respectively, after treatment. The right carpus not only had a large change in temperature pretreatment and posttreatment, but the change in right to left, sagittal asymmetry, from pretreatment to posttreatment as measured with average temperature readings dropped from 6.7°C to 1.4°C or 79%. Furthermore, if we assess the areas over the medial right carpus and lateral front left cannon bone, we see spot temperature changes pretreatment and posttreatment of 6.9°C and 8.6°C, respectively. This would suggest that joint manipulation alone was responsible for a significant decrease in temperature asymmetries and therefore nociceptive neurologic signals from fixated joints responsible

for pretreatment painful static and motion palpation and aberrant subjective behavior. A paired two-tailed t-test was run on 5 minimum temperature values over the areas of interest (bilateral SI joints, lateral front left cannon bone, and lateral and medial right carpus joint) to determine whether there was a statistically significant mean difference between the pretreatment hypothermic areas when compared to the posttreatment hypothermic areas. These hypothermic areas identified on pretreatment thermography averaged 11.7 \pm 3.3°C as opposed to the posttreatment hypothermic average of 16.7 \pm 1.7°C; a statistically significant increase of 5.0°C was seen (95% confidence interval: -8.489 to -1.471), t(4) = 3.9402, P < .05, d = 1.87. Given the statistical significance of the increase in the minimum temperatures after adjustment, it is reasonable to conclude that the adjustment affected the autonomic

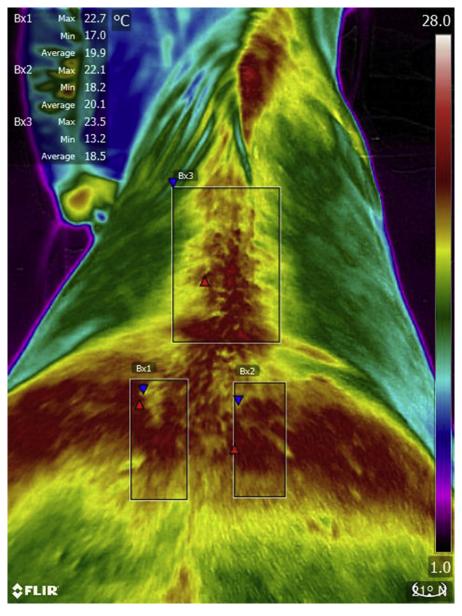

Fig. 7. Post-treatment dorsal thermographic image.

nervous system via mobilization of a fixated joint which manifested as an increase in temperature on posttreatment thermography. This change in temperature follows the reported mechanism that chronic pain has on the autonomic nervous system by Von Schweinitz [14]. As a practitioner, we can qualitatively assess the differences pretreatment and posttreatment by looking at the temperature linear color distribution of Figs. 1–3, 7–9. Temperature linear color distribution is defined by FLIR as "An image-displaying method where the color information in the image is distributed linearly to the temperature values of the pixels." [15] Confounding variables such as a dry hair coat; controlled environment with no direct overhead lighting or ventilation; no use of medications or previous treatments

within 24 hours; no red flags that would contradict care; no contact with saddle, blanket, or other materials within 20 minutes before imaging; no intense physical exertion 2 hours before imagining; and others were controlled for by following the Veterinarian Guidelines for Infrared Thermography set by the American Academy of Thermography [5]. To add further support to our conclusion, we attempted to create an intrastudy control group to help identify other possible confounding variables that could have affected the gelding's surface temperature. We analyzed large areas of the gelding's body pretreatment and posttreatment to see how much the gelding's whole body temperature had changed as a result of treatment (Figs. 1–3, 7–9). When we average all 15 different areas

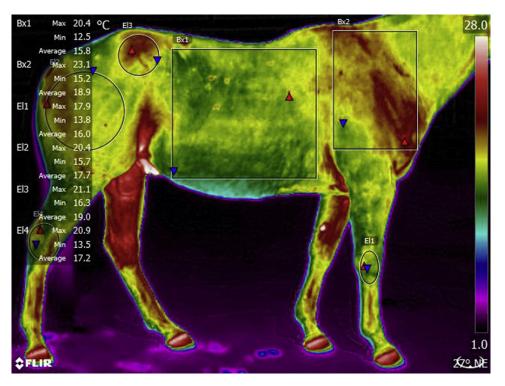

Fig. 8. Post-treatment right lateral thermographic image.

pretreatment and posttreatment, the difference is an overall decrease of 0.2°C. Furthermore, if we remove our regions of interest, the difference is an overall decrease of

0.1°C. This would lead us to believe that possible confounding variables, such as environment or muscle activity, had a negligible effect in the time between images. Other

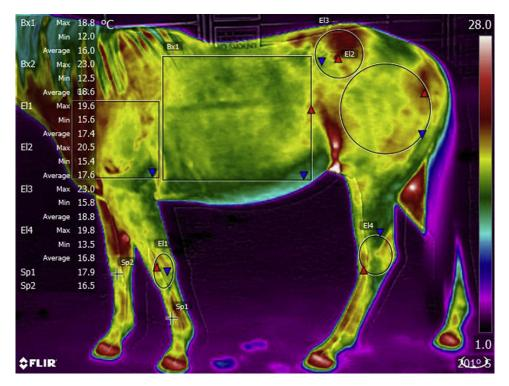

Fig. 9. Post-treatment left lateral thermographic image.

possible variables would be the angles the pictures were taken at pretreatment and posttreatment and the size of the sample boxes used to assess temperatures in the FLIR Tools/Tools + program (Wilsonville, OR).

5. Conclusion

In conclusion, prethermographic and postthermographic images indicate a significant change in the autonomic nervous system after joint manipulation of the joint fixations found using the gelding's static and motion palpation findings. This would suggest that this gelding's pain and performance issues were the direct result of joint fixations. A larger study that could implement statistical analysis is warranted to address the effects of joint manipulation on joint dysfunction using thermography as an objective measure.

Acknowledgments

No third-party funding or support was received in connection with this study or the writing or publication of the manuscript. Funding sources did not have any involvement in the study design, data analysis and interpretation, or writing and publication of the manuscript. Informed consent was obtained before treatment. This study was done in compliance of the Animal Welfare Act (AWA). This study has the oversight of an Institutional Animal Care and Use Committee (IACUC). The authors declare that there were no conflicts of interest. Special thanks to Kelli Greenwald, MS, for her technical contributions.

References

- American Veterinary Chiropractic Association–Chiropractic, Spinal., American Veterinary chiropractic association–chiropractic, Spinal., N.p., n.d. Web. 23 Jan. 2017.
- [2] Powell A. Research on animal chiropractic, www.animalchiropractic. us/chiropractic-research/researchpapers. Accessed January 23, 2017.
- [3] Haussler KK. The role of manual therapies in equine pain management. Vet Clin North Am Equine Pract 2010;26:579–601.
- [4] Haussler KK. Back problems. Chiropractic evaluation and management. Vet Clin North Am Equine Pract 1999;15:195–209.
- [5] Veterinary Guidelines for infrared thermography. AAThermology. N. p., 2016. Web. 20 Jan. 2017.
- [6] Haneline MT, Young M. A review of intraexaminer and interexaminer reliability of static spinal palpation: a literature synthesis. J Manipulative Physiol Ther 2009;32:379–86.
- [7] Fernández-de-las-Peñas C, Downey C, Miangolarra-Page JC. Immediate changes in radiographically determined lateral flexion range of motion following a single cervical HVLA manipulation in patients presenting with mechanical neck pain: a case series. Int J Osteopath Med 2005;8:139–45.
- [8] Tunley BV, Henson FMD. Reliability and repeatability of thermographic examination and the normal thermographic image of the thoracolumbar region in the horse. Equine Vet J 2004;36:306–12; Graf von Schweinitz D. Thermographic diagnostics in equine back pain. Vet Clin North Am Equine Pract 1999;15:161–78.
- [9] Parwar BL, et al. Horner's syndrome and dissection of the internal carotid artery after chiropractic manipulation of the neck. Am J Ophthalmol 2001;131:523–4.
- [10] Pickar JG. Neurophysiological effects of spinal manipulation. Spine J 2002;2:357–71.
- [11] Yanmaz LE, Okumus Z, Dogan E. Instrumentation of thermography and its applications in horses. J Anim Vet Adv 2007;6:858–62.
- [12] Welch A, Boone R. Sympathetic and parasympathetic responses to specific diversified adjustments to chiropractic vertebral subluxations of the cervical and thoracic spine. J Chiropr Med 2008;7:86–93.
- [13] Turner TA. Thermography as an aid to the clinical lameness evaluation. Vet Clin North Am Equine Pract 1991;7:311–38.
- [14] Graf von Schweinitz D. Thermographic diagnostics in equine back pain. Vet Clin North Am Equine Pract 1999;15:161–78.
- [15] Systems, Inc. FLIR. FLIR Tools software for PC and Mac. FLIR Tools Software for Mac and PC FLIR Systems. N.p., n.d. Web. 24 Jan. 2017.